

09/96/263
1a/9

Fig 1A



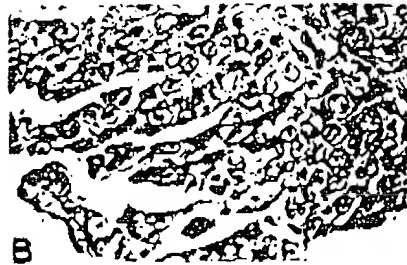

Fig. 1B

Fig. 1C

0992729660

This micrograph displays a histological section with a dense population of cells. The cells exhibit a variety of shapes, including rounded and elongated forms, with prominent nuclei. The overall appearance suggests a tissue section stained with hematoxylin and eosin (H&E), showing cellular detail and tissue architecture.

Fig. 1F

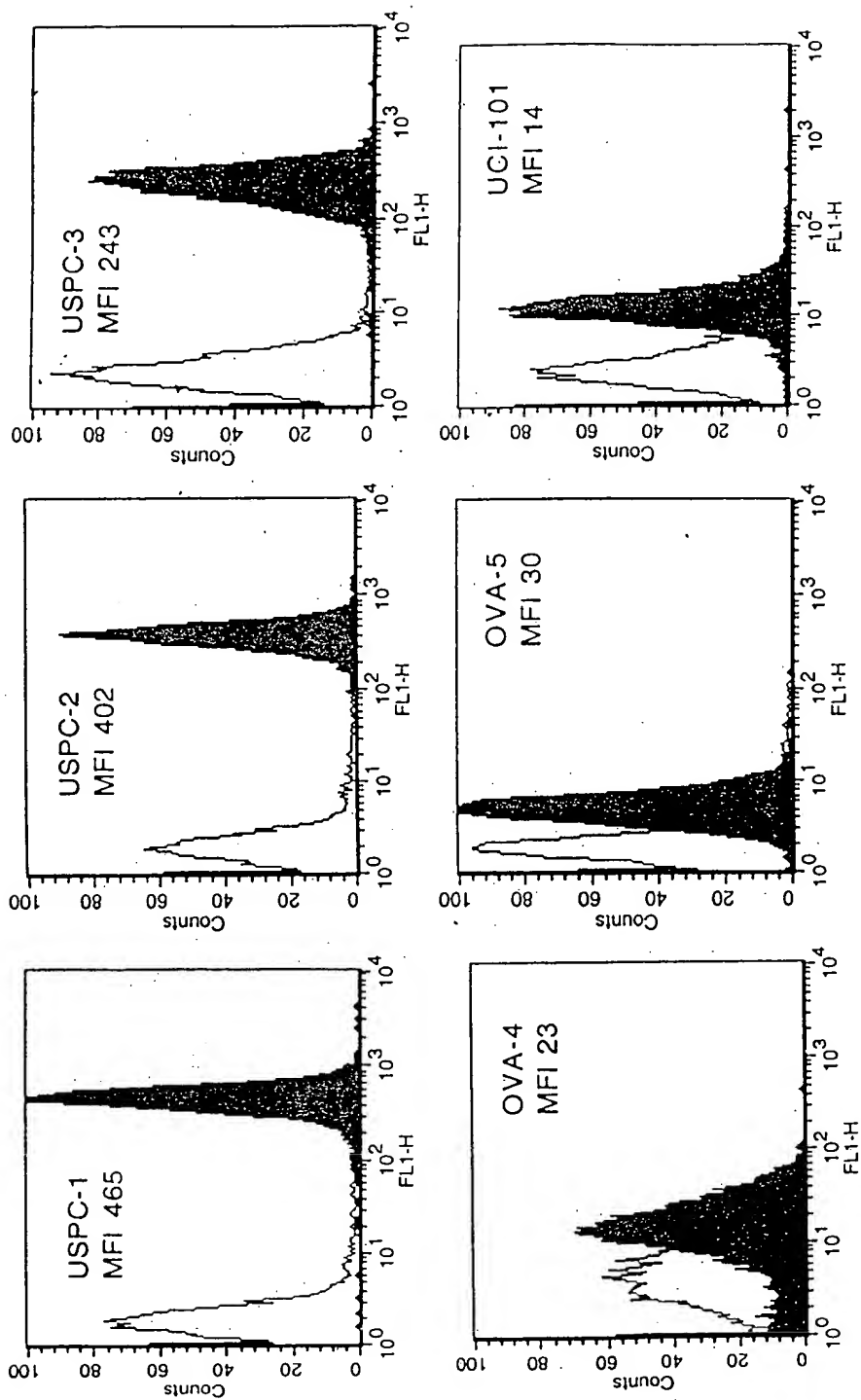

Fig. 2A

T08260" E9229660

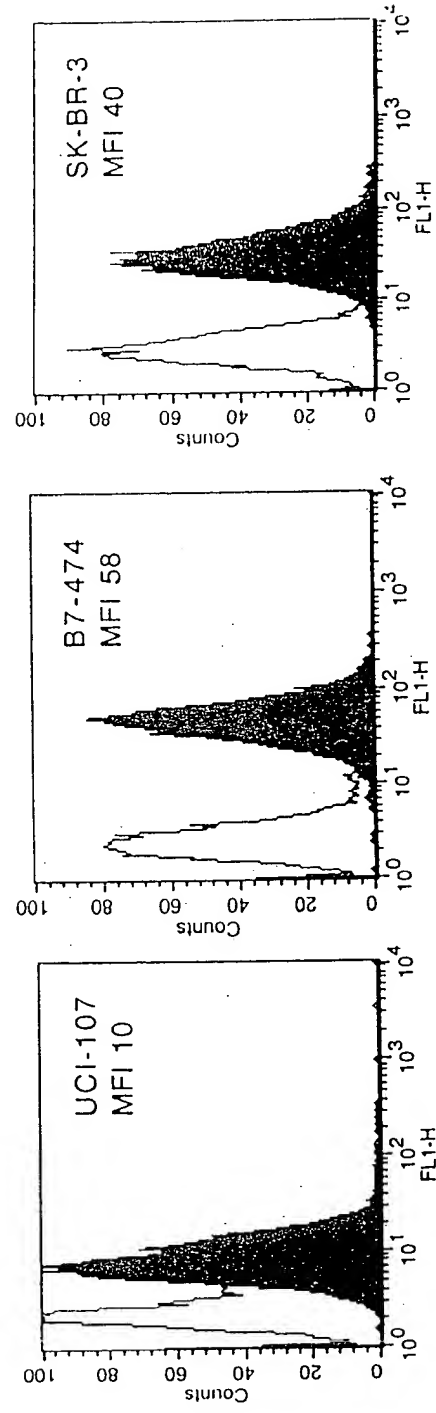

Fig. 2B

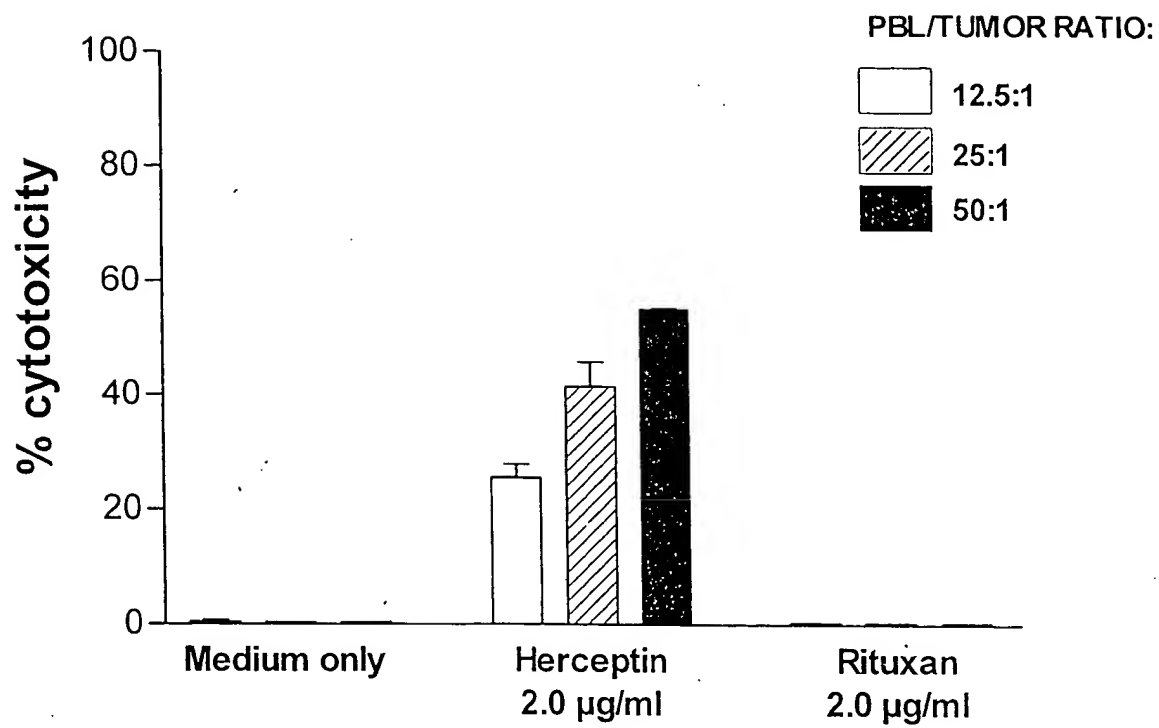

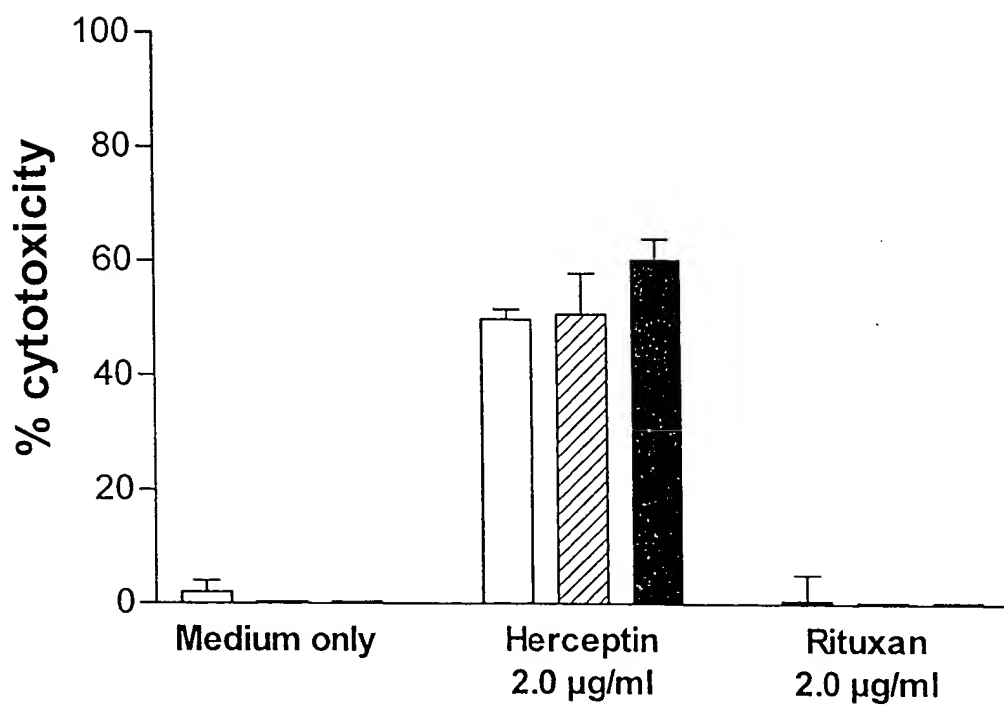

Fig. 3

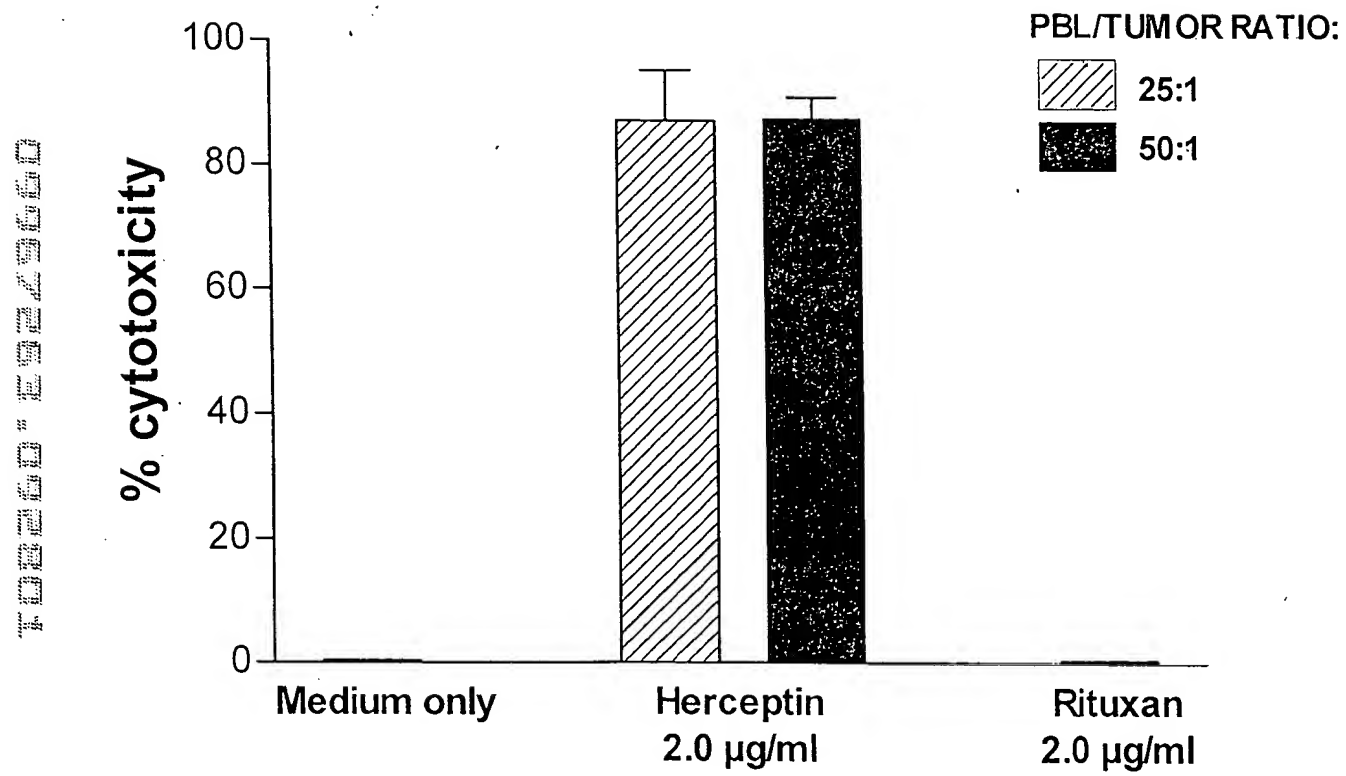

Fig. 4

Fig. 5A



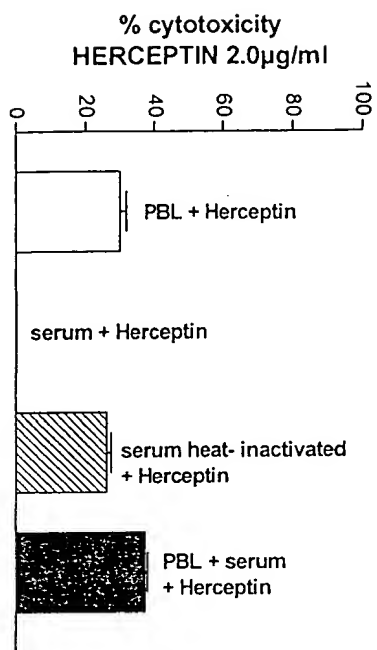

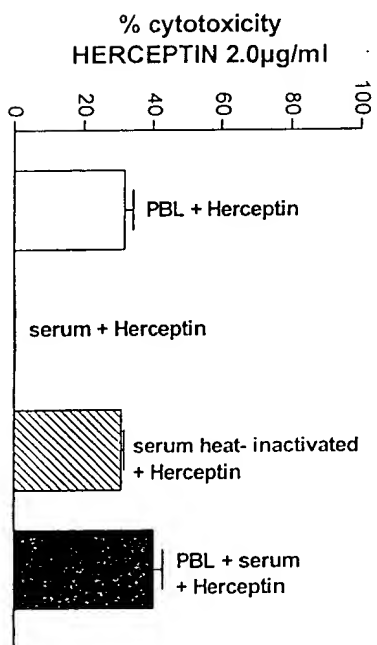

Fig. 5B

103260-292960

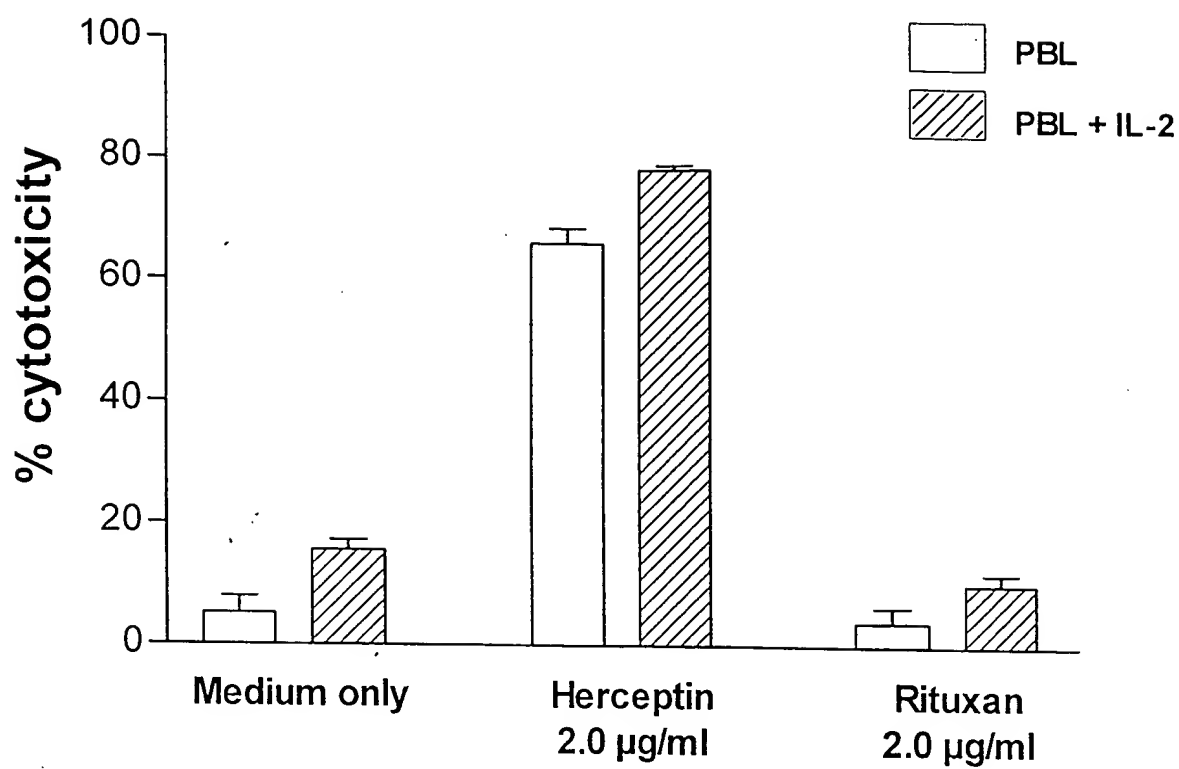

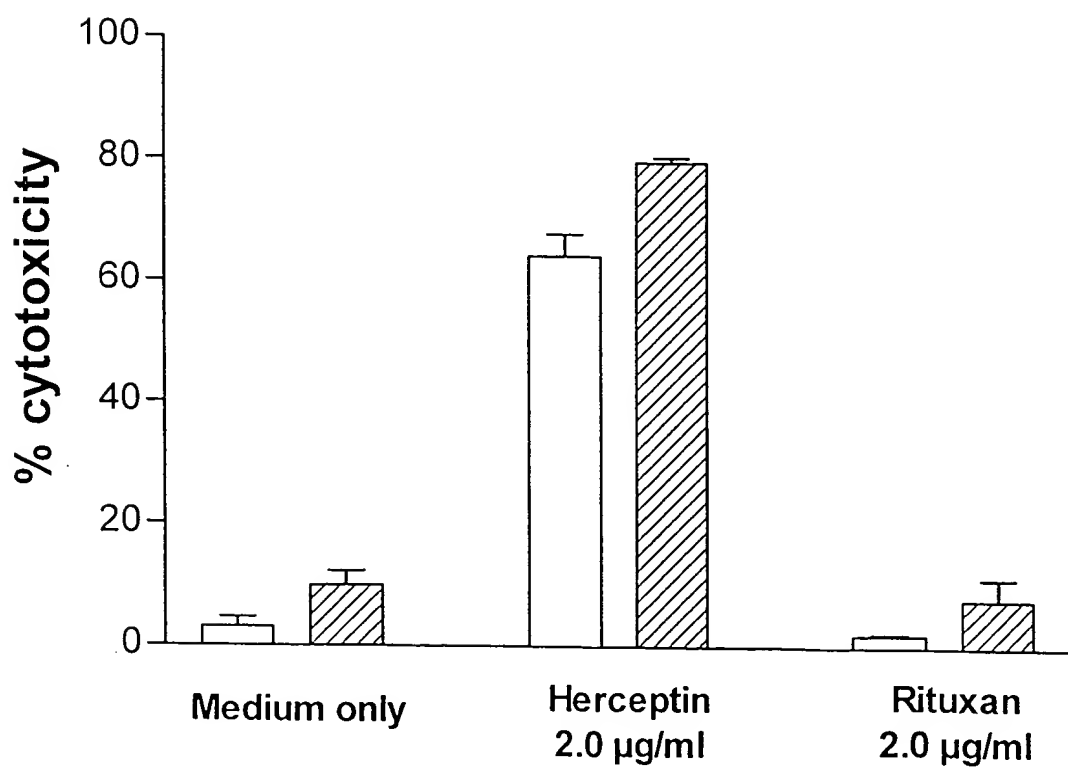

Fig. 6